TRANSPLANTATION OF ADIPOSE-DERIVED MESENCHYMAL STEM CELLS IN REFRACTORY CROHN'S DISEASE: SYSTEMATIC REVIEW

Transplante de células-tronco mesenquimais derivadas do tecido adiposo na doença de Crohn refratária: revisão sistemática

Luana **BERNARDI**¹, Carlos Henrique Marques dos **SANTOS**³, Verônica Assalin Zorgetto **PINHEIRO**¹, Rodrigo Juliano **OLIVEIRA**^{1,2}, Andreia Conceição Milan Brochado **ANTONIOLLI-SILVA**^{1,2}

How to cite this article: Bernardi L, Santos CHM, Pinheiro VAZ, Oliveira RJ, Antoniolli-Silva ACMB. Transplantation of adipose-derived mesenchymal stem cells in refractory Crohn's disease: systematic review. ABCD Arq Bras Cir Dig. 2019;32(4):e1465. DOI: /10.1590/0102-672020190001e1465

From the ¹Programa de Pós-Graduação em Saúde e Desenvolvimento na Região Centro-Oeste, Faculdade de Medicina, Campo Grande, MS, Brazil; ²Centro de Estudos em Células Tronco, Terapia Celular e Genética Toxicológica, Hospital Universitário Maria Aparecida Pedrossian, Campo Grande, MS, Brazil; 3Departamento de Coloproctologia, Hospital Universitário Maria Aparecida Pedrossian, Universidade Federal de Mato Grosso do Sul, Campo Grande, MS, Brazil (1Postgraduate Program in Health and Development in the Center-West Region, Faculty of Medicine, Campo Grande, MS, Brazil; 2Stem Cell Study Center, Cell Therapy and Toxicological Genetics. Maria Aparecida Pedrossian University Hospital, Campo Grande, MS, Brazil; ³Coloproctology Department, Maria Aparecida Pedrossian University Hospital, Federal University of Mato Grosso do Sul, Campo Grande, MS, Brazil

HEADINGS - Crohn disease. Mesenchymal stem cell transplantation. Adipose tissue.

Correspondence:

Andreia Conceição Milan Brochado Antoniolli-Silva E-mail: andreia@corporesanosaude.com.b

Financial source: none Conflict of interest: none

Received for publication: 21/12/2018 Accepted for publication: 09/04/2019

DESCRITORES - Doença de Crohn. Transplante de células-tronco mesenquimais. Tecido adiposo. ABSTRACT - Background: Crohn's disease is a pathological condition that has different options of treatment, but there are patients who need other therapeutic approach, such as the use of adipose-derived mesenchymal stem cells. Aim: Systematic literature review to determine the different ways of adipose-derived mesenchymal stem cells administration in humans with luminal refractory and perianal fistulizing Crohn's disease. Methods: It was conducted a search for articles (from 2008 to 2018) on PubMed and ScienceDirect databases using the keywords Crohn's disease, fistulizing Crohn's disease, luminal Crohn's disease and transplantation of mesenchymal stem cells or mesenchymal stem cells or stromal cells. Thirteen publications were selected for analysis. Results: Only one study referred to the luminal Crohn's disease. The number of cells administered was variable, occurring mainly through subcutaneous adipose tissue by liposuction. It could be highlighted the autologous transplant with exclusive infusion of mesenchymal stem cells. The procedures involved in pre-transplant were mainly curettage, setons placement and stitching with absorbable suture, and conducting tests and drug treatment for luminal Crohn's disease. During transplant, the injection of mesenchymal stem cells across the fistula path during the transplant was mainly on the intestinal tract wall. Conclusion: Although the use of mesenchymal stem cells is promising, the transplant on the luminal region should be more investigated. The injection of mesenchymal stem cells, exclusively, is more explored when compared to treatment with other products. The preparation of the fistulizing tract and the location of cell transplantation involve standardized health care in most studies.

RESUMO - Racional: Há diferentes opções de tratamento para a doença de Crohn, porém, em alguns casos, há a necessidade de outras abordagens terapêuticas, como o uso de célulastronco mesenguimais derivadas do tecido adiposo. Objetivo: Revisar sistematicamente a literatura para determinar as diferentes formas de administração das células-tronco mesenquimais derivadas do tecido adiposo em seres humanos com doença de Crohn refratária luminal e fistulizante perianal. Método: Buscaram-se artigos publicados entre 2008 e 2018 nas bases de dados PubMed e ScienceDirect, pelos descritores: Crohn's disease, fistulizing Crohns disease, luminal Crohns disease e transplantation of mesenchymal stem cells ou mesenchymal stem cell ou stromal cells. Treze artigos foram selecionados. Resultados: Somente um trabalho se referiu à doença luminal. A quantidade de células administradas foi variável, obtendo-se principalmente do tecido adiposo subcutâneo por lipoaspiração. Destacou-se o transplante autólogo com a infusão exclusiva de células-tronco mesenquimais. Os procedimentos realizados no pré-transplante foram principalmente o de curetagem, colocação de setons e suturas com fio absorvível, e de exames e tratamento medicamentoso para a doença luminal. No transplante, ocorreu a injeção das células por todo o trajeto fistuloso, principalmente nas paredes do trato. Conclusão: Embora o uso de células-tronco mesenquimais seja promissor, o transplante na região luminal deve ser mais investigado. A injeção exclusiva de células-tronco mesenquimais é mais explorada quando comparada ao tratamento conjunto com outros produtos. A forma de preparo do trato fistuloso e o local de transplante envolvem cuidados médicos padronizados na maioria dos estudos.

This is an open-access article distributed under the terms of the Creative Commons Attribution License.

INTRODUCTION

rohn's disease (CD) is an inflammatory bowel disease (IBD) that compromises the person's health because of its chronic and relapsing condition on the gastrointestinal tract¹. Among the most common complications of this disease, there is the perianal fistulas, which form when there is an abnormal connection between the intestinal wall and other organ or the skin^{7,23}. Its prevalence varies geographically, with Brazil the only country from Latin America considered with high incidence of cases^{2,32}. Besides that, perianal fistulas can affect about 28% of patients within 20 years after diagnosis¹⁴.

Although there are different options for control of the clinical condition, there are refractory patients to treatment, and requiring other options to control gastrointestinal inflammation or to promote the healing process. The use of adipose-derived mesenchymal stem cells (MSC) has shown benefits, being capable to enhance the regeneration and repair of damaged tissues²⁵. Its effectiveness is due primarily to the immunomodulatory and anti-inflammatory potencial³, in addition to the fact that most of the treatments do not declare the occurrence of adverse reactions associated with the transplant¹⁰. Besides that, the MSCs have high proliferation and differentiation capacity. Although they can be isolated from different tissues, getting through the adipose tissue is considered the largest source, by giving low morbidity and discomfort to the patient, as they can be obtained in large quantities and through easy isolation techniques²².

It is still controversial in the literature the most appropriate technique for the MSCs transplant. As an example, there are a variety of agents administered in perianal fistulas, like fibrin glue, plugs, hyperosmolar glucose solution and doxycycline, among others²⁰ some inserted along with the stem cells. In addition, it is noticed a disparity about the best body location of adipose tissue to obtain the MSCs, the amount of these cells being administered in therapy, the type of transplant, among other controversial factors.

Thus, the aim of this study was to realize a sistematic review of the literature to determine the different ways of adipose-derived MSC administration in humans with luminal refractory and perianal fistulizing CD.

METHODS

Articles based on PubMed and ScienceDirect databases and published on the last 10 years (from january 2008 to december 2018) were evaluated. The search for abstracts was performed using the Boolean operator [AND] between the following keywords: Crohn's disease, fistulizing Crohn's disease, luminal Crohn's disease and transplantation of mesenchymal stem cells or mesenchymal stem cell or stromal cells.

Studies were selected through the following inclusion criteria: a) favorable/unfavorable results from the process of intervention on perianal fistula or intestinal tract lumen/ mucosa; b) sample composed of individuals with refractory Crohn's disease; c) published between 2008 and 2018 and; d) studies related to treatments with adipose-derived MSCs. It was adopted the following exclusion criteria: a) reviews, editorials, commentaries or letters; b) without complete methodological description (objectives, methods and results); c) studies not regarding the treatment with adipose-derived MSCs; d) studies of fistulas in nonperianal localization; e) studies not regarding patients with other IBD than CD and; f) studies not regarding patients with refractory CD. It was also considered as an exclusion criterion duplicated articles, which were manually deleted.

According to the eligibility criteria, two authors (LB and ACMBAS) selected the studies independently in two stages: evaluating the title and summary and, subsequently, by reading the full text. Disagreements were resolved by consensus.

Intervention with MSCs in luminal and fistulizing perianal CD

For both subthemes were found, respectively, a total of 11,525/7.680 articles (PubMed: 982/522 and ScienceDirect: 10,543/7,158). The descriptors used were: Crohn's disease (Mesh), luminal Crohn's disease (TIAB), mesenchymal stem cells transplantation (Mesh), mesenchymal stem cell (Mesh) and stromal cells (Mesh) for 'luminal Crohn's disease' and Crohn's disease (Mesh), fistulizing Crohn's disease (TIAB), mesenchymal stem cells transplantation (Mesh), mesenchymal stem cell (Mesh) and stromal cells (Mesh) for 'fistulizing perianal Crohn's disease'. The exclusion was as follows, respectively: reviews, editorials, commentaries or letters (1,813/1,915); incomplete methodoloy (12/9); intervention without the use of adipose-derived MSCs (110/134); studies using animal models (98/86); studies not regarding patients with refractory CD (213/323); have not been published in the last 10 years (9,247/5,175); and duplicated articles (30/23). After the inclusion and exclusion criteria were applied, it has remained, respectively: 02/15 articles (PubMed: 01/10 and ScienceDirect: 01/09), which were read in full. Then, for the subtheme "luminal Crohn's disease" was excluded one article that was not in accordance with the criterion: studies regarding the treatment with adipose-derived MSCs. For the subtheme "perianal fistulizing Crohn's disease" we excluded three more studies that were not consistent with the criterion: sample composed of individuals with refractory Crohn's disease. In this way, a total of 01/12 studies remained (Figure 1), respectively, Which have been tabulated, with the description of the following items: type of CD, reference and study design, number of participants, source of MSCs, quantity of MSCs, type of transplant, follow up (Figure 2) and; previous action for MSCs transplantation (Figure 3).

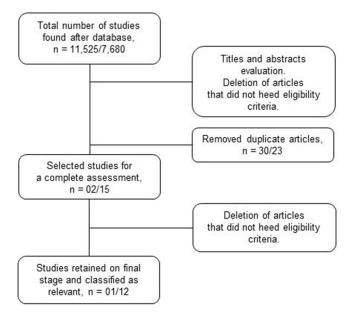

FIGURE 1 - Flowchart of the selection process-related articles with the themes "luminal Crohn's disease" and "perianal fistulizing Crohn's disease", respectively

Type of CD	Reference and Study Design	Number of participants	Origin of MSCs	Quantity of MSCs	Type of transplant	Follow up (months)
Luminal	Taddio et al. ²⁹ Case report	1	NS	2 x 10 ⁶ cells/kg/infusion 2 infusions	NS	NS
	Garcia-Olmo et al. ¹⁵ Clinical trial phase II	50	Subcutaneous (abdominal region) by liposuction	1 st dose = 2 x 10 ⁷ 2 nd dose (if necessary) = 6 x 10 ⁷ cells	Autologous	12
	Herreros et al. ¹⁸ Clinical trial phase III	200	Subcutaneous (abdominal region) by liposuction	1^{st} dose = 2 x 10^7 2^{nd} dose (if necessary) = 6 x 10^7 cells	Autologous	12
	De La Portilla et al. ¹¹ Clinical trial phase I-lla	24	Subcutaneous by liposuction	1^{st} dose = 2 x 10^7 2^{nd} dose (if necessary) = 4 x 10^7	Allogeneic	6
Fistulizing	Cho et al. ⁶ Clinical trial phase I	10	Subcutaneous (abdominal region) by liposuction or subcutaneous (thigh region) by extraction	Group 1 = 1 x 10 ⁷ Group 2 = 2 x 10 ⁷ Group 3 = 4 x 10 ⁷	Autologous	8
	Cho et al. ⁷ Clinical trial phase II	41	Subcutaneous by liposuction or extraction	Fistula diameter < 1cm = $3x10^7$ cells/cm Fistula diameter > 1cm and ≤ 2cm = $6x10^7$ cells/cm 2^{nd} dose (if necessary) = $4.5x10^7$ cells/cm	Autologous	24
	Sanz-Baro et al. ²⁷ Case reports	5	Subcutaneous (abdominal region) by liposuction	Patient 1 = 6.6 x 10 ⁷ and 2 x 10 ⁷ Patients 2, 3, 4 and 5: 2 x 10 ⁷ and 4 x 10 ⁷	Autologous and Allogeneic	Patient 1 = NS /Patient 2 = 18 / Patient 3 = 18 / Patient 4 = 17 / Patient 5 = NS
	García-Arranz et al. ¹⁶ Clinical trial phase I-lla	11	NS	1 st dose = 2 x 10 ⁷ 2 nd dose (if necessary) = 4 x 10 ⁷	Allogeneic	25
	Panés et al. ²⁴ Clinical trial phase III	107	Subcutaneous by liposuction	1.2 x 10 ⁸	Allogeneic	6
	Dietz et al. ¹² Clinical trial phase I	18	Subcutaneous (abdominal region) by extraction	20 x 10 ^e cells/plug	Autologous	6
	Philandrianos et al.26	1	By liposuction	SVF = 150 ml / Microfats = 14 ml	Autologous	6
	Clinical trial phase I Wainstein et al. ³⁰		Subcutaneous by			
	Clinical trial phase III	Clinical trial phase III 9	liposuction	liposuction 1 x 10° a 1.2 x 10°	Autologous	21 to 37
	Panés et al. ²⁵ Clinical trial phase III	103	Subcutaneous by liposuction	1.2 x 10 ⁸	Allogeneic	25

CD=Crohn's disease; MSC=mesenchymal stem cell; SVF=stromal vascular fraction; NS=non-specified

FIGURE 2 - Characteristics of the mesenchymal stem cells transplantation studies in perianal fistulas and in the intestinal lumen of patients with refractory Crohn's disease

Type of CD	Reference	Actions prior to MSC transplantation	MSC transplantation
Luminal	Taddio et al. ²⁹	Physical examination, colonoscopy, magnetic resonance imaging and laboratory tests. Drug treatment with dapsone and prednisone. Pretreatment of cells with IFN-gamma	Two systemic infusion of MSCs.
	Garcia-Olmo et al. ¹⁵	Curettage of the fistulous tracts and closing of the internal opening with Vicryl stitches	Injection of MSCs, with a long and thin needle, in t walls of the tract: half in the intersphincteric canals adjacent to the internal opening and half in the wall the tract in the direction of the external opening Sealing of tracts with fibrin glue.
	Herreros et al. ¹⁸	Curettage of the fistulous tracts and closing of the internal opening with Vicryl stitches	Injection of MSCs, with a long and thin needle, in walls of the tract: half in the intersphincteric canals adjacent to the internal opening and half in the wal the tract in the direction of the external opening Sealing of tracts with fibrin glue.
	De La Portilla et al. ¹¹	Curettage of the fistulous tracts and closing of the internal opening with absorbable suture and pretreatment of cells with IFN-gamma	Injection of MSCs, with a long and thin needle, in walls of the tract: half in the intersphincteric canals adjacent to the internal opening and half in the wal the tract in the direction of the external opening Superficial injection (up to 2mm)
Fistulizing	Cho et al. ⁶	Curettage of the fistulous tracts and closing of the internal opening with Vicryl stitches	Injection of MSCs with double syringe in the walls the tract: the whole fistula was filled with a solution thrombin, Fibrinogen and MSCs. The quantity of c was proportional to the size of the fistula
	Cho et al. ⁷	Curettage of the fistulous tracts and closing of the internal opening with Vicryl stitches	Injection of MSCs with double syringe in the walls the tract: the whole fistula was filled with a solution fibrina glue and MSCs. The quantity of cells wa proportional to the size of the fistula
	Sanz-Baro et al.27	Closing of the internal opening with absorbable suture	Injection of MSCs in the rectal mucosa, near th internal opening
	García-Arranz et al.18	Curettage of the fistulous tracts and addition of vaginal or rectal graft (if necessary)	Injection of MSCs in the submucosal area of the fis tract and in the vaginal opening
	Panés et al. ²⁴	Curettage of the fistulous tracts and, if necessary, seton placement. Removal of seton and suturing of the internal opening with absorbable suture of polyglactin	Injection of MSCs, with a long and thin needle, Ha the dose infused through the canal in the tissuu around the internal opening of the fistula, and th other half through the external opening in the wall the fistula, making several microbubbles in this process. Superficial injection (up to 2mm)
	Dietz et al. ¹²	Curettage of the fistulous tracts, seton placement with subsequent removal	Intraoperative placement of a plug filled with MSC which was passed through the tract and fixed in t internal opening of the fistula using 4 to 6 suture External aperture has been extended to allow pro drainage
	Philandrianos et al. ²⁶	Curettage of the fistulous tracts and, if necessary, seton placement. Removal of seton and suturing of the internal opening with absorbable suture	Injection of the SVF, with a 25 G needle, in the fis wall and adjacent tissue; and microfats injection, a 21 G cannula around the fistula. The internal opening was closed with absorbable sutures.
	Wainstein et al.30	Curettage of the fistulous tracts, seton placement with subsequent removal and closing of internal opening with endorectal graft	Injection of MSCs with PRP, with needle, in the internal opening of the fistula and in the fistulated t
	Panés et al. ²⁵	Curettage of the fistulous tracts and, if necessary, seton placement. Removal of seton and suturing of the internal opening with absorbable suture of polyglactin	Injection of MSCs, with a long and thin needle, in walls of the tract: Half through the anus canal, in tissue around the internal opening of the fistula, a the other half through the external opening in the w of the fistula. Superficial injection (up to 2mm)

CD=Crohn's disease; MSC=mesenchymal stem cell; NS=non-specified; INF= interferon; SVF=stromal vascular fraction; PRP=platelet-rich plasma

FIGURE 3 - Assessment of the mesenchymal stem cells transplantation in perianal fistulas and in the intestinal lumen of patients with refractory Crohn's disease.

RESULTS

The main features found in the 13 included studies are detailed in Figures 2 and 3. Among these, one study is about luminal CD^{28} and the other 12 about perianal fistulizing $CD^{6,7,11,12,15,16,18,24,25,26,27,30}$.

Review of the central objective

Forms of administering the MSCs in the fistulized perianal tract and in the intestinal lumen of patients with refractory CD

Regarding the dose of MSCs, the number of transplanted cells ranged from $2x10^6$ to $1,2 x10^8$ cells^{24,25,29}, and two studies infused a cell volume proportional to the size of the fistula^{6,7} and other studies the amount of cells obtained from culture, regardless of the size of the fistula. With respect to the infusion of cells with other substances, in two studies the MSCs underwent a pre-treatment with interferon gamma (*IFN*- γ)^{11,29} and only five had the MSCs injected with a mixed solution of thrombin and fibrinogen⁶, platelet-rich plasma³⁰ or fibrin glue^{6,7}.

The obtainance of adipose tissue was held from similar sources. Ten studies made use of subcutaneous tissue^{6,7,11,12,15,18,24,25,27,30} five of which from the abdominal region^{6,12,15,18,27}, one from the thigh region⁶ and others have not reported^{7,11,16,24,25,26,29,30}. Ten studies obtained the adipose tissue through liposuction technique^{6,7,11,15,18,27,24,26,29,30}, and three also obtained through the extraction technique for obtaining microfragmented adipose tissue^{6,7,12}. Two studies did not report the local nor the way of obtaining the adipose tissue^{16,29} and one reported only as obtained tissue²⁶.

The comparison of the transplantation method of the MSCs was possible only for perianal fistulizing CD. Five studies conducted allogeneic transplantation^{11,16,24,25,27} and eight autologous transplantation^{6,7,12,15,18,26,27,30} and one²⁷ held one or the other type of transplant in the course of the investigation, depending on the patient. For the perianal fistulizing CD, transplantation occurred by systemic infusion²⁹.

Regarding the preparation of fistulous tracts for cellular infusion, 11 studies described the performance of curettage procedures^{6,7,11,12,15,16,18,24,25,26,30}, one the drainage procedure³⁰, ten described closure of internal fissures with absorbable suture^{6,7,11,12,15,18,24,27,25,26}, five with the description of prior placement of seton and subsequent withdrawal before the cell infusion^{12,24,25,26,30}, and two of them described the use of grafts (vaginal and/or rectal) to close the fissures^{16,30}.

On the use of instruments for the infusion of cells, a study performed the procedure through the introduction of plugs with MSCs¹², and the others did the application directly in the fistula with a surgical needle^{6,7,11,15,16,18,24,25,26,30}. The majority performed the procedure for the extraction of MSCs in a laboratory environment for subsequent injection in the fistulas. However, one study²⁶ performed the injection of the stromal vascular fraction derived from adipose tissue and the microfats graft in the fistula.

The description of the transplant procedure proved to be homogeneous in most studies. The injection of MSCs throughout the fistulous pathway, mainly in the walls of the tract, was present^{6,7,11,15,18,24,25,26}, highlighting a superficial injection of up to 2 mm in some studies^{11,24,25}. The closure of the fistula after the cell injection was cited by few authors, by means of fibrin glue^{15,18} or absorbable suture²⁶.

DISCUSSION

Characteristics of the mesenchymal stem cells transplantation studies in the fistulous tract and in the intestinal lumen

This study shows the growing interest in adiposederived MSCs transplantation by different techniques, having as a common goal to potentiate the treatment of patients with refractory CD that have or not perianal fistulas. The results indicate that the literature lacks when this approach turns to patients with luminal CD. In a recent literature review²², it is observed that systemic infusions of MSCs to treat luminal CD have been experienced, having the bone marrow as the preferred source of these cells. In the paper of Bor and coworkers³, only four studies aiming to treat luminal CD with systemic infusion of MSCs were raised. Among these, three had as source the bone marrow and one, the umbilical cord. These facts contribute to justify the inclusion of only one paper in this review, suggesting that there should be more attempts to make use of adipose tissue as a source of MSCs.

The quantity of transplanted cells has varied among the studies. This may be justified by different techniques of isolation and culture in vitro, which causes different protocols leading to different influences on the growth of MSCs. Thus, the use of various culture media, cell density and hypoxia, use of flasks of different sizes, as well as the addition of growth factors during cultivation, besides the characteristics of the donor (age, gender, ethnicity, body mass index and medical history), type of adipose tissue (yellow/ brown) and localization (subcutaneous/visceral fat)⁴, may interfere on the final result. Some studies have described the use of supplements that assist the cell expansion process, such as the fetal bovine^{6,12,15,16,24,25}, human albumin¹¹ and fibroblast growth factor^{6,7}. However, the optimum dosage to increase cure rates remains an important issue to be defined, along with the ideal time for repeated injections and the optimization of treatment protocols²⁰.

Although the analysis of the isolation and expansion protocols of stem cells is not the focus of this review, its standardization can guarantee that MSC-based therapies become generalized approaches. About this aspect, there is a slight disparity between the place where adipose tissue is obtained in the articles analyzed. Among those who made the information available, the adipose tissue of the subcutaneous region was the most required, mainly by the liposuction technique. Some tissues are richer in MSCs than others, what makes them more used²². In fact, the subcutaneous adipose tissue is considered an easily and accesible source of large amounts by minimally invasive procedures (aspiration or liposuction⁴⁾. Liposuction is considered low-invasive, inexpensive and provides an adequate number of cells even in small amounts²². Besides that, the abdomen is the most common site of adipose tissue collection, followed by the trochanteric and inner regions of the thighs and knees¹⁹, which is also in agreement with this present review.

Obtaining sufficient quantities of MSCs in vitro, the clinical application of these in the patient may occur in autologous or allogenic way²². It is worth mentioning that the ability to inhibit immune responses³ also confers on MSC protection against transplant rejection. However, the risk of allogeneic-derived MSC being rejected by immunocompetent patients is greater⁵. In the present review, most of the selected studies opted for autologous transplantation⁸. This type of transplant is considered the best option, because the chances of stimulating an immunological response is practically none²². Another point to consider is that the survival of autologous MSC in the body is superior when compared to a material from a donor⁵.

Regarding the product that can be transplanted in the patient with refractory CD, different alternatives were used in the articles, such as the exclusive use of MSC^{6,7,11,} ^{12,15,16,18,24,25,27,30}, the stromal vascular fraction (SVF) and the microfats²⁶. The mechanism of tissue regeneration due



the SVF and the graft of small fat particles (microfats) has been investigated⁹. The SVF consist of a heterogeneous populations of cells, including the MSCs, but with a variable presence among the patients (\approx 3% is composed of MSC)¹⁷. According to Salgado et al.²⁸, this fraction is capable to promote angiogenesis, wound healing and stem cell differentiation, what could be due to its paracrine effects of the cells. Besides that, the microfats transplantation is associated with correction of scars and wound healing, for example⁹. However, <u>Philandrianos</u> et al.²⁶, even obtaining good results, have presented the first literature report that made a combined use of both products to treat perianal fistula on CD, which raises the need for more studies by comparing the effectiveness of the three treatments.

A case series¹⁵ verified the treatment of enterocutaneous perianal fistula with adipose-derived MSCs and with the SVF. Patients who have received the in vitro-expanded MSCs had a greater cure obtainance when compared with the other group. The use of SVF can promote good results; however, due its heterogeneous cell population, it is mandatory to understand its mechanism of action before introducing it in the regular clinical practice, issue that has been under a wide discussion when it comes to the transplant of stem cells. On the other hand, Philandrianos et al.²⁶ referred that the perspective of cost-effectiveness of treatment should be taken into consideration, since obtaining the SVF requires only a few hours, and not weeks as is the case of stem cells culture, allowing liposuction and reinjection on the same day. Thus, it is understood that new therapeutic strategies have been investigated for the treatment of patients with perianal fistula associated with refractory CD, But that the feasibility of these procedures should be tested in larger groups of patients, as well as the comparison of their efficacy.

Assessment of the mesenchymal stem cells transplantation in perianal fistulas and in the intestinal lumen

The transplant itself requires the preparation of the region that will receive the product (MSC, SVF or microfats). The studies, which made information available, reported similar care to the participants before performing the transplant (Figure 3). Three stages showed patterns, such as curettage of the fistulated epithelium tracts, placement and posterior removal of setons and suturing of the tracts with absorbable sutures. The curettage process promotes the exposure of MSC to a healthy tissue, being considered an effective and recognized mechanism among the treatments. In this process, the placement of setons can be useful by avoiding the formation of abscesses, since it maintains clean the path of the fistula, but it can lead to the formation of a fibrotic tissue in some cases which would decrease the local blood supply for the injection of cells. Moreover, among the studies that made use of setons, the moment it was placed ranged from 1-2^{24,25,26} weeks up to 4-6 weeks³⁰ before the suture of the fistula and the cell injection, with removal immediately before these steps. Among the absorbable sutures specified, it was cited Vicryl® and polyglactin stitches. Regardless not having any restriction about the type of suture material, the use of polyglactin suture was the most indicated by the literature¹⁷.

During the cell injection process, the use of fibrin glue was cited, both in combination with MSCs^{6,7,18} and to close fistula after cell infusion¹⁵. Kotze et al.²⁰ described that the surgical management of removal of setons and the curettage process can be considered the best approach before injecting the glue. The glue is not considered a cytotoxic product, is capable of stimulating the cellular adhesion and growth, being studied as a vehicle for the MSCs in regenerative medicine³¹. In this respect, the interest in the application of fibrin glue, especially in conjunction treatment with stem cells in perianal fistula, is associated with the healing

capacity, both by angiogenic action of the fibrin matrix¹³ and by MSCs, as by capacity of secretion of cellular growth and differentiation factors⁸. However, its application in combination with MSCs must be careful, since there is no sufficient scientific evidence for its recommendation, and does not yet exist a protocol defined for its use¹⁷.

Several biological therapies for treatment of refractory CD have been explored and have been identified in the present study. It can be mentioned the use of tissue grafts¹⁶, plugs filled with cells¹² and the application of platelet-rich plasma³⁰. The use of these therapies in conjunction with the MSCs appears in the interest of improving the effectiveness of treatment, reducing the risk of incontinence in patients. Thus, there is a need for studies that compare the effectiveness of different modes of administration of the MSCs, as well as direct and exclusive administration of the cells is superior to use in conjunction with biological therapies. However, it is known that these can be useful also to maintain the MSCs in place administered by a longer time, which may contribute to an increase in the rates of cure²¹.

Although the MSC-based treatment can increase the regenerative capacity of the tissue, improving surgical results, there is still no clear surgical guidelines for the application of stem cell therapy¹⁷. In this review, the administration site of these cells proved standard on most studies, with the infusion on both internal and external holes of fistula, giving special attention to the injection on the walls of the fistulous tract^{6,7,11,15,18,24,25,30}. These techniques are in accordance with the recent published step by step protocol on the treatment of perianal fistula with MSCs¹⁷. In this, the authors add that the cells should not be injected in contact with the lumen of the fistula, or away from the walls of the tract, once they exert local effect and can be eliminated with post-operative secretions.

CONCLUSION

We can conclude that the use of adipose-derived MSCs is promising featured mainly for autologous transplantation. However, the transplant in the luminal region should be more investigated. The exclusive injection of MSCs in perianal fistula is best exploited when compared to treatment together with other products, which should be used with caution and present standard techniques to be used in clinical studies. Between the transplantation of MSCs or the SVF, the latter has been studied, but without enough evidence if it performs the same effective action about the healing process of perianal fistula. On the other hand, the form of preparation of the fistulated region, as well as the location of the cell transplant, was standard among most authors, demonstrating that the studies were following similar medical care.

ORCID

Luana Bernardi: 0000-0002-8650-3105 Carlos Henrique Marques Dos Santos: 0000-0001-5226-0355 Verônica Assalin Zorgetto Pinheiro: 0000-0001-8898-4216 Rodrigo Juliano Oliveira: 0000-0003-3514-3346 Andreia Conceição M. B. Antoniolli-Silva: 0000-0002-2525-7019

REFERENCES

- 1. Baumgart DC, Sandborn WJ. Crohn's disease. Lancet. 2012; 380:1590-1605.
- 2. Behzadi P, Behzadi E, Ranjbar R. The Incidence and Prevalence of Crohn's Disease in Global Scale. SOJ Immunol. 2015;3(2):1-6.
- Bor R, Fábián A, Farkas K, Molnár T, Szepes Z. Human mesenchymal stem cell therapy in the management of luminal and perianal fistulizing Crohn's disease - review of pathomechanism and existing clinical data. Expert Opin Biol Ther. 2018;18(7):737-745.

5/6

- Baer PC, Geiger H. Adipose-Derived Mesenchymal Stromal/StemCells: Tissue Localization, Characterization, and Heterogeneity. Stem Cells Int. 2012; 2012:812693.
- Barkholt L, Flory E, Jekerle V, Lucas-Samuel S, Ahnert P, Bisset L, Büscher D, Fibbe W, Foussat A, Kwa M. Risk of tumorigenicity in mesenchymal stromal cell-based therapies-bridging scientific observations and regulatory viewpoints. Cytotherapy. 2013;15:753-759.
- Cho YB, Lee WY, Park KJ, Kim M, Yoo HW, Yu CS. Autologous adipose tissue-derived stem cells for the treatment of Crohn's fistula: a phase I clinical study. Cell Transplant. 2013;22:279-285.
- Cho YB, Park KJ, Yoon SN, Song KH, Kim DS, Jung SH, et al. Long-Term Results of Adipose-Derived Stem Cell Therapy for the Treatment of Crohn's Fistula. Stem Cells Transl Med. 2015;4(5):532-7.
- Cherubino M, Rubin JP, Miljkovic N, Kelmendi-Doko A, Marra KG. Adipose-derived stem cells for wound healing applications. Ann Plast Surg. 2011;66:210-5.
- Cohen N, Shani O, Raz Y, Sharon Y, Hoffman D, Abramovitz L, et al. Fibroblasts drive an immunosuppressive and growth-promoting microenvironment in breast cancer via secretion of Chitinase 3-like 1. Oncogene. 2017;36(31):4457-4468.
- Dave M, Mehta K, Luther J, Baruah A, Dietz AB, Faubion WAJR. Mesenchymal Stem Cell Therapy for Inflammatory Bowel Disease: A Systematic Review and Meta-analysis. Inflammatory Bowel Disease. 2015;21(11):2696-707.
- 11. De la Portilla F, Álba F, García-Olmo D, Herrerías JM, González FX, Galindo A. Expanded allogeneic adipose-derived stem cells (eASCs) for the treatment of complex perianal fistula in Crohn's disease: results from a multicenter phase I/IIa clinical trial. Int J Colorectal Dis. 2013;28:313-323.
- 12. Dietz AB, Dozois EJ, Fletcher JG, Butler GW, Radel D, Lightner AL, et al. Autologous mesenchymal stem cells, applied in a bioabsorbable matrix, for treatment of perianal fistulas in patients with Crohn's disease. Gastroenterology. 2017;153:59-62.
- Dvorak HF, Harvey VS, Estrella P, Brown LF, McDonagh J, Dvorak AM. Fibrin containing gels induce angiogenesis. Implications for tumor stroma generation and wound healing. Lab Invest. 1987;57:673-86.
- Eglinton TW, Barclay ML, Gearry RB, Frizelle FA. The spectrum of perianal Crohn's disease in a population-based cohort. Dis Colon Rectum. 2012;55:773-777.
- Garcia-Olmo D, Herreros D, Pascual I, Pascual JA, Del-Valle E, Zorrilla J, De-La-Quintana P, Garcia-Arranz M, Pascual M. Expanded adiposederived stem cells for the treatment of complex perianal fistula: a phase II clinical trial. Dis Colon Rectum. 2009;52:79-86.
- García-Arranz M, Herreros MD, González-Gómez C, De La Quintana P, Guadalajara H, Georgiev-Hristov T, et al. Treatment of Crohn's-Related Rectovaginal Fistula WithAllogeneic Expanded-Adipose Derived Stem Cells: A Phase I-IIa Clinical Trial. Stem Cells Transl Med. 2016;5(11):1441-1446.
- 17. Georgiev-Hristov T, Guadalajara H, Herreros MD, Lightner AL, Dozois EJ, García-Arranz M, et al. A Step-By-Step Surgical Protocol for the Treatment of Perianal Fistula with Adipose-Derived Mesenchymal Stem Cells. J Gastrointest Surg. 2018;Jul 31.

- Herreros MD, Garcia-Arranz M, Guadalajara H, De-La-Quintana P, Garcia-Olmo D. Autologous expanded adipose-derived stem cells for the treatment of complex cryptoglandular perianal fistulas: a phase III randomized clinical trial (FATT 1: fistula advanced therapy trial 1) and long-term evaluation. Dis Colon Rectum. 2012;55:762-772.
- 19. Hamza A, Lohsiriwat V, Rietjens M. Lipofilling in breast cancer surgery. Gland Surg. 2013;2:7-14.
- Kotze PG, Shen B, Lightner A, Yamamoto T, Spinelli A, Ghosh S, et al. Modern management of perianal fistulas in Crohn's disease: future directions. Gut. 2018;67(6):1181-1194.
- 21. Lightner AL, Wang Z, Zubair AC, Dozois EJ. A Systematic Review and Meta-Analysis of Mesenchymal Stem Cell Injections for the Treatment of Perianal Crohn's Disease: Progress Made and Future Directions. Dis Colon Rectum. 2018;61(5):629-640.
- 22. Mishra T, Sarswat A, Mishra K, Srivastava A. Inflammatory bowel diseases: current therapeutic approaches and potential of using stem cells. J Stem Cell Res Ther. 2017;2(2):00057.
- Passos MAT, Chaves FC, Chaves Junior N. The importance of colonoscopy in inflammatory bowel diseases. ABCD, arq. bras. cir. dig., 2018;31(2):0102-6720.
- Panés J, García-Olmo D, Van Assche G, Colombel JF, Reinisch W, Baumgart DC, et al. ADMIRE CD Study Group Collaborators. Expanded allogeneic adiposederived mesenchymal stem cells (Cx601) for complex perianal fistulas in Crohn's disease: a phase 3 randomised, double-blind controlled trial. Lancet. 2016;388:1281-1290.
- 25. Panés J, García-Olmo D, Van Assche G, Colombel JF, Reinisch W, Baumgart DC, et al. Long-term Efficacy and Safety of Stem Cell Therapy (Cx601) for Complex Perianal Fistulas in Patients With Crohn's Disease. Gastroenterology. 2018;154(5):1334-1342.
- 26. Philandrianos C, Serrero M, Grimaud F, Magalon J, Visée C, Velier M, et al. First clinical case report of local microinjection of autologous fat and adipose-derived stromal vascular fraction for perianal fistula in Crohn's disease. Stem Cell Res Ther. 2018;9(1):4.
- 27. Sanz-Baro R, García-Arranz M, Guadalajara H, De La Quintana P, Herreros MD, García-Olmo D. First-in-Human Case Study: Pregnancy in Women With Crohn's Perianal Fistula Treated With Adipose-Derived Stem Cells: A Safety Study. Stem Cells Transl Med. 2015;4(6):598-602.
- Salgado AJ, Reis RL, Sousa N, et al. adipose tissue derived stem cells secretome: soluble factors and their roles in regenerative medicine. Curr Stem Cell Res Ther. 2010;5:103-110.
- Taddio A, Tommasini A, Valencic E, Biagi E, Decorti G, De Iudicibus S, et al. Failure of interferon-? pre-treated mesenchymal stem cell treatment in a patient with crohn's disease. World J Gastroenterol. 2015;21(14):4379-84.
- Wainstein C, Quera R, Fluxá D, Kronberg U, Conejero A, López-Köstner F, et al. Stem cell therapy in refractory perineal Crohn's disease: long-term follow-up. Colorectal Dis. 2018;Jan 6.
- Wu Xiuwen, Ren Jianan, Jieshou Li. Fibrin glue as the cell-delivery vehicle for mesenchymal stromal cells in regenerative medicine. Cytotherapy. 2012;14:555-562.
- 32. Xu M, Zhu P, Wang H, Yang B, Chen H, Zeng L. Analysis of the clinical characteristics of perianal fistulising crohn's disease in a single center. ABCD, arq. bras. cir. dig. 2019;32:0102-6720.