DISCUSSION

There are no pathognomonic signs and symptoms of mesenteric cyst; However, paper presented by Santana et al.11 reporting 18 cases showed abdominal pain and mass (72%), vomiting and constipation; one patient presented with acute abdomen pain. Palpation usually presents itself painless, smooth contour and well defined with mobility in the transverse direction and around its axis (Tillaux signal)²⁻¹¹ The increase in abdominal volume is slow, progressive and late noticed in some cases, mingling with ascites in about 18-20%. There are few reports of malignant mesenteric cysts, usually low-grade sarcomas. Kurtz et al. reviewed 162 cases and found only 3% of malignant transformation, all in adults. Are incidental findings during laparotomy or imaging, up to 40 % of cases. Acute abdomen occurs when there is rupture, infection, bleeding or twisting of the cyst, and confused with appendicitis or aortic aneurysm.

Laboratory tests little help the diagnosis. Simple X-rays of the abdomen may show calcifications; arteriography and intestinal transit may show compressive mass. However, ultrasonography, computed tomography computed and magnetic resonance imaging are the exams that provide better diagnosis.

Once diagnosed, all mesenteric cyst should be resected in order to avoid their complications²⁻¹¹, recurrence, malignant transformation and possible complications (hemorrhage, torsion, obstruction, traumatic rupture and infection)⁸⁻¹². Internal drainage may be an option when there is possibility of short bowel syndrome. In selected cases laparoscopic approach can be used¹³⁻¹⁵.

Santana et al.¹¹ classified them as pathologically serous, bloodserous, chylous, with blood. In this case hydatid cist was also placed on judgment in the differential diagnosis, before the end of lymphangioma.

REFERENCES

- Alvarez C et all.Linfangioma cístico do pâncreas. Revista do Colégio Brasileiro de Cirurgiões: Vol. 27 – 6 -n.430.
- Blss DP, Coffin CM, Bower RJ, et al.Mesenteric cyst in children. Surgery 1994; 115(5):571-7.
- Boecha TP. et al. Linfangioma Abdominal na Crianças: Apresentação de 8 casos. Jornal de Pediatria 1996; - Vol. 72, N°5.
- Cardoso Araújo F. Landim Machado F , Perdigão B. F-Linfagioma Cístico: Uma rara apresentação de abdomen agudo: Revista do Colégio Brasileiro de Cirurgiões .Vol. 27 – no 2 —137
- Chung MA, Brandt ML, St-Vil D et al:Mesenteric cyst in children. J Pediat Surg 1991; 26(11):1306-.
- Coelho UCJ. Manual De Clínica Cirúrgica. São Paulo. Ed. Atheneu, 2009. Vol. 2. Pág. 1662.
- Liew SCC, Glenn DC, Storey DW.Mesenteric cyst: Aust.N.Z.J. Surg 1994; 64(11):741-744.
- 8. Mackenzien DJ, Shapiro SJ, Gordon LA, Ress R. Laparoscopic excision of a mesenteric cyst. J Laparoendosc Surg. 1993; 3(3):295-9.
- Okumu M, Salman T, Gürlen N, Salman N.Mesenteric cyst infected with non-typhoidal salmonella infection. Pediatr Surg Int. 2004; 20(11-12):883-5
- 10. Pereira JF, Trindade PS, Velasco AA, Salum PT. Linfangioma Orbitrario: Relato de Caso. Arq Bras Oftalmol 2010;73(1):84-87.
- 11. Santana B, et al. Cisto Mesenterico e Aspectos Clínicos e anatomopatologicos. Rev. Col. Bras.Cir 2010; 37(4): 260-264.
- Shamiyeh A, Rieger R, Schrenk P, Wayand W. Role of laparoscopic surgery in treatment of mesenteric cysts. Surg Endosc. 1999;13(9):937-9
- 13. Tucker SM. Vascular lesions of the orbit. In: Duane's clinical ophthalmology. Philadelphia 2000: Lippincott-Raven.
- Vara-Thorbeck C, Méndez RT, Hidalgo RH, et al. Laparoscopy resection of a giant mesenteric cystic lymphangioma. Eur J Surg 1997; 163: 395-6.
- Wootton-Gorges SL, Thomas KB, Harned RK, Wu SR, Stein-Wexler R, Strain JD. Giatt cystic abdominal masses in children. Pediatr Radiol. 2005; 35(12):1277-88.

ABCD Arq Bras Cir Dig Letter to the Editor 2014;27(2):161-162

INADVERTENT TATTOOING OF ADJACENT LARGE BOWEL: A CASE REPORT AND REVIEW OF LITERATURE

Tatuagem inadvertida de intestino grosso adjacente: relato de caso e revisão da literatura

Itai **GHERSIN**¹, Gideon **SROKA**², Bassel **HAJ**², Dana Shaylovsky **GHERSIN**¹ Ibrahim **MATTER**²

From the ¹Rappaport Faculty of Medicine, Technion, Israel Institute of Technology and ²Department of Surgery, Bnai Zion Medical Center, Haifa, Israel

Correspondence:

Itai Ghersin E-mail address: ighersin@gmail.com Financial source: none Conflicts of interest: none

Received for publication: 15/01/2013 Accepted for publication: 23/11/2013

INTRODUCTION

Marking of colonic lesions which require surgical resection prior to surgery is of extreme importance, especially since laparoscopic approach is becoming increasingly common in colonic resections. Endoscopic tattooing of lesions, using dyes such as India ink, is recommended in such cases¹, and is currently the most commonly used marking technique. This procedure was found to be both effective and safe in several studies.^{2,3}

Several side effects and complications of India ink tattooing have been reported. Among them are localized leakages of ink into the peritoneal cavity, which were mostly asymptomatic³, and transmural injection of India ink into adjacent structures, such as small bowel⁴ and rectus muscle.⁵ However, we were not able to find any reports describing transmural injection of India ink into adjacent segments of large bowel, which prompted us to submit our case.

We present the case of a patient who underwent endoscopic tattooing of a colonic lesion prior to surgery. At laparotomy we noticed that the India ink was injected through the colon wall into an adjacent segment of large bowel, thus leading to inaccurate marking of the lesion.

CASE REPORT

A 75 year old woman, with a history of hypothyroidism and essential hypertension, underwent a screening colonoscopy for the first time in her life. It is worth noting that the patient was asymptomatic. Colonoscopy revealed two polyps which were deemed endoscopically unresectable: one at the cecum and one at 40 cm from the anus. Both were biopsied, and a marking with India ink was made distal to the lesion at 40 cm in order to easily locate it at surgery. Both biopsies showed tubulovillous adenoma with areas of high grade dysplasia.

Further workup, including complete blood count, liver enzymes, CEA levels, chest x-ray and abdominal CT, was normal.

It was decided to proceed to surgery. We initially attempted to perform a laparoscopic resection, but due to

severe intra-abdominal adhesions a conversion to open laparotomy was made. At laparotomy, a dark discoloration was seen at the distal transverse colon, about 100 cm from the anus, with no tattooing noted distally. It is worth noting that the transverse colon was in contiguity with the descending colon. Due to the discrepancy between the area of tattooing according to the colonoscopy report and the tattooed segment visualized at laparotomy, the possibility of inadvertent transmural injection was considered, and as a result we performed a complete dissection of the left colon and sigma, which enabled us to palpate the small lesion in the descending colon. A subtotal colectomy was performed in order to remove of both colonic lesions. Primary functional end to end anastomosis between the terminal ileum and the sigmoid colon was constructed.

During examination of the surgical specimen the cecal lesion was easily found, while the more distal lesion was seen at the descending colon. The India ink marking was in the transverse colon. It was apparent that the inaccurate marking was a result of a transmural injection of India ink through the wall of the descending colon into the transverse colon. The surgical margins of resection appeared to be free of tumor.

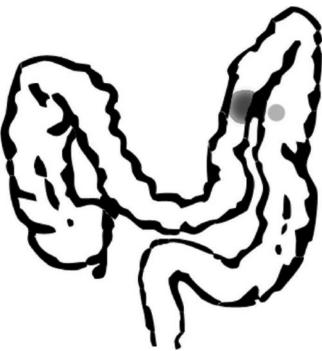

FIGURE 1 - Inaccurate marking of a colonic lesion: this illustration demonstrates the location of India ink marking at the transverse colon (dark red) relative to the location of the lesion at the descending colon (light red). Illustration by Dana Shaylovsky Ghersin

Postoperatively the patient made an uneventful recovery. Upon histologic examination of the surgical specimen the distal lesion turned out to be a moderately differentiated adenocarcinoma that invaded the submucosal layer, without involvement of the muscular layer (T1). The cecal lesion was a tubulovillous adenoma with areas of high grade dysplasia. The proximal, distal and radial margins of resection were free of tumor, as were all 13 examined lymph nodes (N0).

DISCUSSION

Colonic lesions that require surgical excision may be difficult to localize at surgery, especially in the laparoscopic approach, since the surgeon cannot palpate small colonic lesions. Hence it is crucial to localize lesions prior to surgery.

India ink tattooing is often used to mark a colonic lesion during endoscopy. Multiple studies have shown this technique to be effective and safe^{2,3}, with minimal complications and side effects^{6,7}. Some reports, however, have described several possible side effects and complications of this procedure. These include the development of reactive lymph node swelling⁸, idiopathic inflammatory bowel disease⁹, an inflammatory pseudotumor showing granulomatous inflammation on biopsy¹⁰, and clinically silent localized peritonitis⁸ following India ink tattooing.

Park et al³ reported that localized leakages of ink into the peritoneal cavity were identified in 6 out of 63 patients who underwent pre-operative colonic lesion marking with India ink. Five of these patients were asymptomatic, while the sixth complained of mild chilling, without fever or abdominal pain.

Transmural injection of India ink through the colon wall into adjacent structures has also been reported. Bahadursingh et al⁴ described inadvertent injection into the small bowel wall, which simulated intestinal infarction at laparotomy. Alba et al⁵ described a case of injection through the colon wall into the rectus muscle, causing a rectus muscle abscess.

In our case report, the injection of India ink into an adjacent large bowel segment probably occurred due to the presence of significant adhesions between the transverse colon and the descending colon. The discrepancy between the area of tattooing according to the colonoscopy report and the tattooed segment visualized at laparotomy led us to suspect in a marking error, and as a result we performed a complete dissection of the left colon and sigma, so we were able to palpate the small lesion in the descending colon. The conversion from laparoscopic to open surgery made it easier for us to recognize the marking error, as it is harder to notice such errors during laparoscopy.

REFERENCES

- Hilliard G, Ramming K, Thompson J Jr, Passaro E Jr. The elusive colonic malignancy. A need for definitive preoperative localization. Am Surg. 1990 Dec;56(12):742-4.
- Yeung JM, Maxwell-Armstrong C, Acheson AG. Colonic tattooing in laparoscopic surgery - making the mark? Colorectal Dis. 2009 Jun;11(5):527-30.
- Park JW, Sohn DK, Hong CW, Han KS, Choi DH, Chang HJ et al. The usefulness of preoperative colonoscopic tattooing using a saline test injection method with prepackaged sterile India ink for localization in laparoscopic colorectal surgery. Surg Endosc. 2008 Feb;22(2):501-5.
- Bahadursingh AM, Driver M, Koenig CL, Longo WE. Inadvertent transmural India ink tattooing simulating intestinal infarction. Am J Surg. 2003 Jan;185(1):88-9.
- Alba LM, Pandya PK, Clarkston WK. Rectus muscle abscess associated with endoscopic tattooing of the colon with India ink. Gastrointest Endosc. 2000 Oct;52(4):557-8.
- McArthur CS, Roayaie S, Waye JD. Safety of preoperation endoscopic tattoo with india ink for identification of colonic lesions. Surg Endosc. 1999 Apr;13(4):397-400.
- Shatz BA, Weinstock LB, Swanson PE, Thyssen EP. Long-term safety of India ink tattoos in the colon. Gastrointest Endosc. 1997 Feb;45(2):153-6.
- Fu KI, Fujii T, Kato S, Sano Y, Koba I, Mera K et al. A new endoscopic tattooing technique for identifying the location of colonic lesions during laparoscopic surgery: a comparison with the conventional technique. Endoscopy. 2001 Aug;33(8):687-91.
- Gopal DV, Morava-Protzner I, Miller HA, Hemphill DJ. Idiopathic inflammatory bowel disease associated with colonic tattooing with india ink preparation--case report and review of literature. Gastrointest Endosc. 1999 May;49(5):636-9. Review.
- Dell'Abate P, Iosca A, Galimberti A, Piccolo P, Soliani P, Foggi E. Endoscopic preoperative colonic tattooing: a clinical and surgical complication. Endoscopy. 1999 Mar;31(3):271-3.