COLORECTAL CANCER: HISTOPATHOLOGICAL PROFILE AND PREVALENCE OF DNA REPAIR SYSTEM DEFICIENCY IN PATIENTS SUBMITTED TO SURGICAL TREATMENT IN A UNIVERSITY HOSPITAL

CÂNCER COLORRETAL: PERFIL HISTOPATOLÓGICO E PREVALÊNCIA DA DEFICIÊNCIA DO SISTEMA DE REPARAÇÃO DO DNA EM PACIENTES SUBMETIDOS A TRATAMENTO CIRÚRGICO EM UM HOSPITAL UNIVERSITÁRIO

Julia Werner de OLIVEIRA^{1®}, Raquel Aguirra de MORAES^{1®}, Samya Hamad MEHANNA^{1®}, Julia Costa LINHARES^{2®}

ABSTRACT - BACKGROUND: Part of colorectal cancer cases occurs due to modifications in the DNA mismatch repair system, which are responsible for microsatellite instability. This alteration results in an unconventional phenotypic pattern of colorectal cancer. **AIMS:** To describe the epidemiological, histopathological and molecular profiles of patients with colorectal cancer who underwent surgical treatment in a reference hospital. METHODS: This is a cross-sectional, retrospective study with a quantitative approach, that included a review of patients' medical records who underwent oncological surgery for colorectal cancer. RESULTS: A total of 122 colorectal cancer cases were identified, with microsatellite instability detected in 8.2% of the sample. The gender distribution was similar, with 52.46% males, and the weighted average age was 63 years (standard deviation±11.65). However, in the microsatellite instability group, the predominant age was below 60 years. Regarding the histological type, adenocarcinoma not otherwise specified accounted for 80.33% of the cases, being the most prevalent in both groups, with the mucinous type being more frequent among the instability cases. The pT3 pathological staging (46.72%) was the most predominant. The topography was more prevalent on the left (60.66%), but there was a significant difference when compared to the group with microsatellite instability, in which 80% of the neoplasms were located on the right (p=0.006). **CONCLUSIONS:** Differences in age and neoplastic topography found in microsatellite instability samples highlight the distinctive presentation pattern of the disease. Recognizing these characteristics is essential for developing prevention strategies, in addition to early and accurate diagnosis of colorectal cancer.

HEADINGS: Microsatellite instability. Colorectal neoplasms. DNA repair enzymes.

RESUMO – RACIONAL: Parte dos casos de câncer colorretal ocorre devido a alterações nas enzimas de reparo do DNA, responsáveis pela instabilidade de microssatélites. Esta alteração resulta em um padrão fenotípico não convencional de câncer colorretal. **OBJETIVOS:** Descrever os aspectos epidemiológicos, histopatológicos e moleculares dos pacientes com câncer colorretal submetidos a tratamento cirúrgico em hospital de referência. **MÉTODOS:** Trata-se de um estudo transversal, retrospectivo com abordagem quantitativa, com revisão de prontuários médicos de pacientes submetidos a cirurgia oncológica por câncer colorretal. **RESULTADOS:** Foram registrados 122 casos de câncer colorretal, com instabilidade de microssatélites detectada em 8,2% da amostra. A distribuição por sexo foi semelhante, sendo 52,46% do sexo masculino, e média ponderada de idade de 63 anos (±11,65), contudo no grupo com instabilidade, a faixa etária predominante foi abaixo de 60 anos. Em relação ao tipo histológico, o adenocarcinoma sem outra especificação representou 80,33% dos casos, sendo o mais prevalente em ambos os grupos, mas com maior frequência do tipo mucinoso em caso de instabilidade. O estadiamento patológico pT3 (46,72%) foi predominante. A topografia da neoplasia foi mais prevalente à esquerda (60,66%), mas houve diferença significativa em relação ao grupo com instabilidade de microssatélites, no qual 80% das neoplasias localizavam-se à direita (p=0,006019). **CONCLUSÕES:** As diferenças de idade e topografia neoplásica encontradas nas amostras com instabilidade de microssatélites destacam o padrão não habitual de apresentação da doença. O conhecimento, portanto, dessas distinções é necessário para o desenvolvimento de estratégias de prevenção, além de diagnóstico precoce e preciso do câncer

DESCRITORES: Instabilidade de microssatélites. Neoplasias colorretais. Enzimas reparadoras do DNA.

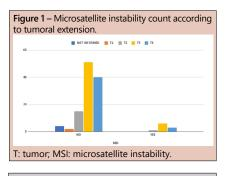

Central Message

In Brazil, colorectal cancer is the second most prevalent cancer in both sexes, after non-melanoma skin cancer. Most patients require surgical intervention for resection; therefore, the anatomopathological characteristics of the neoplasm are critical for determining the therapy. Although cell replication is responsible for the maintenance of the organism, it depends on the deoxyribonucleic acid (DNA) replication — a process that can result in errors due to inadequate incorporation of bases. However, the organism has a process for repairing replication errors that, when detected, corrects them. This process is called the DNA mismatch repair system or mismatch repair (MMR) and is encoded by the genes MLH1, MSH6, MLH2, and PMS2, among others, which collectively are known as repair genes. Mutations or loss of function of these genes result in loss of protein expression and, consequently, in a deficiency of the repair process, resulting in microsatellite instability.

Perspectives

Differences in age and neoplastic topography found in samples with microsatellite instability highlight the unusual pattern of disease presentation. Therefore, knowledge of these distinctions is necessary for developing prevention strategies, in addition to early and accurate diagnosis of colorectal cancer.





witter.com/revista_abcd f facebook.com/Revista-ABCD-109005301640367 in linkedin.com/company/revista-abcd



From ¹Faculdade Evangélica Mackenzie do Paraná – Curitiba (PR), Brazil; ²Hospital Universitário Evangélico Mackenzie, Pathology Service – Curitiba (PR), Brazil.

How to cite this article: Oliveira JW, Moraes RA, Mehanna SH, Linhares JC. Colorectal cancer: histopathological profile and prevalence of DNA repair system deficiency in patients submitted to surgical treatment in a university hospital Arg Bras Cir Dig. 2023;36e1771. https://doi.org/10.1590/0102-672020230053e1771

Correspondence:

Samya Hamad Mehanna. Email: samyahm88@gmail.com

Financial Source: Programa de Iniciação Científica da Faculdade Evangélica Mackenzie do Paraná (PIBIC Mackenzie). Conflict of interests: None Received: 06/16/2023 Accepted: 08/17/2023

Editorial Support: National Council for Scientific and Technological Development (CNPq).



INTRODUCTION

olorectal cancer (CRC) is the second most common cancer in both sexes in Brazil, behind non-melanoma skin cancer. According to the National Cancer Institute (INCA), CRC had the third-highest mortality rate in 2019²⁴. For each year of the 2020–2022 triennium, there were an estimated 20,540 CRC cases in males and 20,470 in females in the country²⁴.

Most of these patients require surgical intervention for tumour resection; therefore, the anatomopathological characteristics of the neoplasm are critical for defining therapy. In addition, staging and patient prognosis are established from the tumour definition by the TNM system (T: tumor, N: lymph node, M: metastases)²⁷.

Although cell replication is responsible for the maintenance of the organism, it depends on the deoxyribonucleic acid (DNA) replication—a process that can result in errors due to inadequate incorporation of bases. However, the organism has a process for repairing replication errors that, upon recognition, corrects them. This process is called DNA mismatch repair system or mismatch repair (MMR) and is encoded by the genes MLH1, MSH6, MLH2, and PMS2, among others, which together are called repair genes⁷.

The repair genes encode four homonymous proteins that function as heterodimers: MLH1-PMS2 and MSH2-MSH6. Thus, mutations or loss of function in these genes cause loss of protein expression and, consequently, in the deficiency of the repair process (dMMR), resulting in microsatellite instability (MSI)^{5,7}.

According to recent research, approximately 15% of CRC patients have sporadic MSI^{7,24}, with hypermethylation of the MLH1 promoter being the most common⁷. Thus, molecular testing for MSI is recommended for patients with CRC due to the impact on therapeutic planning¹⁹. Immunohistochemical analysis is the most accessible method to define the MSI status^{4,21}.

The high rates of CRC incidence and mortality emphasize the need to provide accurate diagnoses for patients. Therefore, initiatives are needed to enhance knowledge and strategies for screening, prevention, and early detection, in addition to the identification of important pathological and genetic alterations, with emphasis on both loss of expression and deficiency in DNA repair enzymes¹⁷.

The purpose of this study was to describe the epidemiological, histopathological and molecular aspects of patients with CRC undergoing surgical treatment at a reference hospital in the state of Paraná.

METHODS

This was a cross-sectional and retrospective study with a quantitative approach, conducted in the city of Curitiba, Paraná State. Medical records of patients were reviewed at the Hospital Universitário Evangélico Mackenzie (HUEM). Data collection occurred between November 2019 and June 2022 by gathering anatomopathological reports of surgical specimens and immunohistochemical studies to assess the state of DNA repair enzymes (MLH1, MSH2, MSH6, and PMS2) of CRC patients undergoing oncology surgery. Patients with missing data in their medical records and/or with incomplete immunohistochemical analyses were excluded. Several variables were considered, such as sex, age, location of the tumour, histological type, and the presence or absence of metastases.

For analysis, data were exported to a Microsoft Office Excel spreadsheet, where descriptive statistics using absolute numbers and percentages were used. The chi-square test was performed when applicable with a significance level of 0.05. The

study was approved by the HUEM Research Ethics Committee under protocol n° 4,901,126, as required by Resolution n° 466/12 of the National Research Council, which regulates scientific research on humans. The data obtained were compared to the literature on this subject.

RESULTS

From November 2019 to June 2022, a total of 122 CRC cases were registered at the hospital's high-complexity care centre and met the inclusion criteria for this study. Table 1 shows the sample characteristics distributed by sex. Males and females were distributed similarly, with a slight predominance of males, accounting for 52.46% of cases. Table 2 presents the distribution of CRC patients by age group (10-year interval). The age group between 61 and 70 years was the most predominant, accounting for 29.51% of all cases.

Table 3 reveals the distribution of histopathological and topographic characteristics of CRC. Adenocarcinoma not otherwise specified (NOS) was found in 80.33% of cases. Regarding categorization according to location, tumours located on the right included the cecum, ascending colon, and transverse colon, while those on the left included the descending colon, sigmoid colon, and rectum, as described in the literature^{9,16}. Tumours on the left were the most frequent, accounting for 60.66% of the sample, while those on the right accounted for

Table 1 - Distribution of patients with colorectal cancer by sex (n=122).

Variables	les n %	
Sex		
Females	58	47.54
Males	64	52.46

Table 2 - Distribution of patients with colorectal cancer by age group (n=122).

Variables	n	%
Age group (years)		
31–40	3	2.46
41–50	20	16.39
51–60	31	25.41
61–70	36	29.51
71–80	26	21.31
81–90	6	4.92

Table 3 - Distribution of histopathological and topographical variables in patients with colorectal cancer (n=122).

· · · · · · · · · · · · · · · · · · ·				
Variables	n	%		
Topography				
Tumour on the right side	48	39.34		
Tumour on the left side	74	60.66		
Histological type				
Mucinous intestinal adenocarcinoma	21	17.21		
Intestinal adenocarcinoma (NOS)	98	80.33		
Others	3	2.46		

NOS: not otherwise specified.

39.34%. Furthermore, 9.84% of patients received neoadjuvant treatment prior to the surgical procedure.

Regarding TNM pathological staging, tumour characteristics, and depth of invasion of the neoplasm, pT3, which invades through the muscularis propria into pericolonic tissues, was predominant (46.72%), followed by pT4 (35.25%), which infiltrates the serous surface. Lesions classified as pT1 (submucosal invasion), and pT2 (muscularis propria invasion) represented a minority of cases (Figure 1).

In regards to regional lymph node metastases (pN), pN1, which involves 1 to 3 lymph nodes, was detected in 34.43% of the sample, while pN2, which involves more than 4 lymph nodes, was found in 15.57%. Patients with no identified metastases (pN0) accounted for 45.08% of the sample, as shown in Figure 2.

Finally, 9.02% of the reports had data on the presence of distant metastases (pM1) with the liver being the most prevalent site.

Table 4 reveals the results of the immunohistochemical analysis of the search for DNA repair enzymes (MLH1, MSH2, MSH6, and PMS2). Cases in which there was preservation and positivity of antibodies were defined as microsatellite stability; cases of loss or abnormal immunoexpression were suggestive of MSI. Abnormal gene immunoexpression was found in 8.2% of the sample.

Table 5 summarizes data on the sex and age of MSI patients. In the sample where MSI was detected, specifically, 70% were men, with no significant difference between sex (p=0.246). Furthermore, 60% of the tumours were NOS adenocarcinoma, which was most prevalent in the age group between 51 and 60 years, accounting for 40% of the sample.

Table 6 shows the results of CRC topography and histological type in MSI patients. Regarding CRC topography, 80% of the

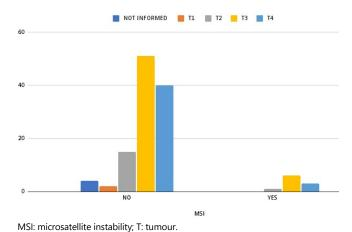

Figure 1 - Microsatellite instability count according to tumoral

tumours were located on the right (p=0.006), contrasting with the general sample. The most predominant histological type in the study sample was NOS adenocarcinoma, which appeared in six out of ten MSI cases, followed by mucinous, which appeared in three cases.

DISCUSSION

The 122 CRC cases surgically treated in a high-complexity health centre were similar to other studies conducted in Brazil^{3,9,10,23-26}. Results showed a slightly higher prevalence of males, accounting for 52.46% of cases. As for the 10 MSI patients, 3 were female and 7 were male.

According to the National Cancer Institute (INCA), in 2021, 9.2% of cancers, except non-melanoma skin cancers, were of colorectal origin in females and 9.1% in males. In terms of the absolute number of CRC cases, there was a slight predominance of males, with 20,540 new cases in 2020 compared to 20,470 females. According to the American Cancer Society (AMS)¹, the estimated total number of new cases in 2022 also had a male predominance, with 80,690 new occurrences compared to 70,340 females.

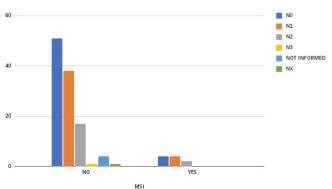

MSI: microsatellite instability; N: lymph node.

Figure 2 - Microsatellite instability count according to lymph node metastases.

Table 4 - Prevalence of DNA repair enzymes expression (MLH1, MSH2, MSH6, and PMS2) detected by immunohistochemistry in colorectal cancer patients (n=122).

Variables	n	%
MSI		
No	112	91.80
Yes	10	8.20

MSI: microsatellite instability.

Table 5 - Distribution of sociodemographic variables in patients with colorectal cancer associated with microsatellite instability (n=10).

Variable				n		
MSI count			Sc	ex		
MSI		F			М	
No		55			57	
Yes		3			7	
MSI count			A	ge		
MSI	31–40	41–50	51–60	61–70	71–80	81–90
No	3	18	27	33	26	5
Yes	0	2	4	3	0	1

MSI: microsatellite instability; F: female; M: male.

Table 6 - Distribution of histopathological and topographic variables of patients with colorectal cancer associated with microsatellite instability (n=10).

Variables		n		
MSI count	Location			
MSI	Tumour on the right	Tumour on the left		
No	40	72		
Yes	8 2			
MSI count	Histological type			
MSI	Mucinous intestinal Adenocarcinoma	Intestinal-type Adenocarcinoma (NOS)	Others	
No	18	92	2	
Yes	3	6	1	

MSI: microsatellite instability; NOS: not otherwise specified.

Regarding the age group, a wide range was found, from 35 to 86 years, with a weighted average of 63 years (standard deviation±11.65). The age groups were also subdivided into 10-year intervals and evaluated (Table 2); 29.51% were between 61 and 70 years old.

Age is a risk factor for CRC development. According to the AMS, CRC is more prevalent after the age of 50, and the mean age of disease diagnosis is 72 years in women and 68 in men¹⁸. Furthermore, the risk of developing CRC increases significantly with each decade of life. According to INCA regarding the risk of CRC occurrence between 2016 and 2018, the probability was 0.4% for those aged between 0 and 49 years, and 3% for those aged 70 years and older¹. In a Brazilian study⁹, of 521 cases of patients who underwent CRC surgery, the mean age was 63 years and there was a wider age range of occurrence (between 50 and 80 years), corroborating the higher disease prevalence in the older population observed in current studies.

Regarding tumour location, CRC can develop throughout the entire large intestine, including the cecum, ascending colon, transverse colon, descending colon, sigmoid colon, and rectum. Considering the general differences, these structures are typically segmented into the right and left colons, with the splenic flexure serving as a divider. The primary topography of CRC is a significant factor in treatment decision-making, in addition to being a prognostic indicator of the patient's survival^{2,3,28}, since the sides are related to various distinct cancer genetic origins.

Loupakis et al.¹⁶ reported a higher prevalence of CRC on the left side, although the prognosis was worse for rightsided colon tumours. A study conducted at Hospital das Clínicas da Faculdade de Medicina da Universidade de São Paulo (HCFMUSP)³, reported that cases of colon cancer on the right side had a significant difference in the age of the individual at diagnosis. The disease were at higher advanced stage at the time of surgery and had a higher occurrence of the mucinous histological type. Another important distinction concerns symptomatology — although cancers on the right side have milder symptoms, such as unnoticed bleeding, which can delay diagnosis, cancers on the left side cause more frequent changes in bowel habits, intestinal transit changes, and obstructions^{3,13,31}. In the analysis of the 122 cases in this study, there was a prevalence of neoplasm on the left side in 60.66% of the individuals; 39.34% on the right side.

Regarding tumour histological type, the NOS was identified in 98 analyses, accounting for 80.33% of the cancers, followed by the mucinous type, which accounted for 17.21%. TNM staging is based on the level of intestinal wall penetration, the number of affected lymph nodes, and the presence or absence of distant metastases²⁶. It is the most important pathological classification in all international CRC guidelines and, therefore, the gold standard classification for disease prognosis⁶, in addition to being relevant for patient-specific therapy planning^{23,24}.

The prevalence of more advanced TNM staging found in this study is in agreement with the literature and with similar studies conducted in other centres^{9,10,25}. This finding is concerning because late diagnosis reduces the cure rate for the disease¹⁰. In this regard, since CRC only becomes symptomatic in advanced stages, structured screening programs using colonoscopy have been implemented worldwide, with the objective of increasing early detection of CRC and reducing its morbimortality⁸.

Colorectal carcinoma has its main genesis in the evolution of a dysplastic polypoid structure. Polyps are tumour masses that protrude into the intestinal lumen as a result of mucosal proliferation due to inflammatory stimuli or tissue architecture disorder. Polyps can be classified as non-neoplastic, such as hyperplastic, hamartomatous, inflammatory, and lymphoid. On the contrary, adenoma-type polyps, which develop from epithelial proliferative dysplasia, are considered precursors of carcinoma. The prevalence of adenomas increases with age, affects both genders similarly, and is associated with a hereditary predisposition to sporadic forms. Histologically, adenomas can be classified into three subtypes: tubular, villous, and tubulovillous²⁰. The risk of malignant transformation is independently associated with polyp size, histological architecture, and degree of dysplasia. High-grade dysplasia is frequently found in villous areas¹⁴.

The development of CRC can occur through two distinct genetic mechanisms: one involving chromosomal instability, which occurs in approximately 85% of typical cases, and the other involving MSI, which occurs in 15 to 20% of cases 11,17,21. Microsatellites are normal segments of DNA with repetitive sequences of nucleotides of defined length. Therefore, the insertion or deletion of nucleotides that causes changes in the number of repetitions or the length of the segment is known as MSI5. This phenomenon is related to the MMR genes, which encode four homonymous proteins that function as heterodimers: MLH1-PMS2 and MSH2-MSH6. Thus, mutations or loss of function in these genes result in the loss of expression of repair proteins and, consequently, in a dMMR, which results in MSI7.

The comprehension of this process explains why MSI can be assessed not only through polymerase chain reaction (PCR) but also through immunohistochemical analysis, with evidence that the latter configures a straightforward and more accessible method and, thus, a viable alternative to PCR. Immunohistochemical analysis is performed using antibodies, mainly anti-MLH1 and anti-MLH2, as well as anti-MSH6 and anti-PMS2, to diagnose the non-expression of MMR proteins (dMMR) and therefore the MSI^{12,15,21,29}.

The mechanism of tumour genesis was the objective of this research. However, a prevalence of only 8.2% was found which is not in agreement with previous studies. This discrepancy may be explained by the limited sample size, as there is a higher prevalence of tumours on the left side, where instability is less frequent.

In cases of cancer associated with MSI, the mucinous histological type is the most predominant ¹⁷. In this study sample, the most predominant histological type was NOS adenocarcinoma, followed by mucinous. However, when the percentages in the overall sample were considered, mucinous adenocarcinoma was more frequent in cancers associated with MSI.

Tumours arising from the pairing error pathway occur mostly in the proximal colon and normally affect younger patients^{8,22,30}. Although the left colon was the most common site in this sample, when we considered only the cases with MSI, 80% of the tumours were located in the right colon and 20% in the left, with a significant difference in topography between the groups with and without MSI. As for age, the majority of MSI patients were between 51 and 60 years old, followed by those between 41 and 50 years old. These findings are in agreement with current research, which shows a higher incidence of this genetic error in patients under the age of sixty^{4,8,13,22,30,31}.

CRC is a public health concern due to its high national and global prevalence, with the majority of cases having a sporadic origin. This study enabled the description of the epidemiological profile of CRC patients with findings comparable to previous studies, including parity between female and male genders and primary location in the rectosigmoid junction.

CONCLUSIONS

The histopathological evaluation indicated a predominance of tubular adenocarcinoma in the pT3 and pN0 stagings. In addition, 8.2% of the patients had a deficiency in the DNA repair system detected by immunohistochemistry, indicating MSI, and there was a difference in the topographic profile of the CRC in the presence of MSI, with MSI being more frequent on the right side of the intestine.

This study's panorama incorporates elements from the medical sciences, providing important characteristics about this population group. The goal is the development of preventive strategies, as well as early and accurate CRC diagnosis.

REFERENCES

- American Cancer Society. Cancer Statistics Center. Estimates. Available at: https://cancerstatisticscenter.cancer.org/?_ga=2.56627501.687678083.1664388078-544034726.1664388077#. Accessed: Nov. 14, 2022.
- Atreya CE, Greene C, McWhirter RM, Ikram NS, Allen IE, Van Loon K, et al. Differential radiographic appearance of BRAF V600E-mutant metastatic colorectal cancer in patients matched by primary tumor location. J Natl Compr Canc Netw. 2016;14(12):1536-43. https:// doi.org/10.6004/jnccn.2016.0165.
- 3. Bustamante-Lopez LA, Nahas SC, Nahas CSR, Pinto RA, Marques CFS, Cecconello I. Is there a difference between right- *versus* left-sided colon cancers? Does side make any difference in long-term follow-up? Arq Bras Cir Dig. 2019;32(4):e1479. https://doi.org/10.1590/0102-672020190001e1479.
- Castoldi DF, Malafaia O, Santos-Neto PH, Postiglioni TV, Vasconcelos C, Bremer FP, et al. Is there a clinical pathological correlation of colorectal adenocarcinoma with the immunohistochemical expression of OPN and ABCB5? Arq Bras Cir Dig. 2021;33(4):e1569. https://doi.org/10.1590/0102-672020200004e1569.
- delaChapelleA.Microsatelliteinstability.NEnglJMed.2003;349(3):209-10. https://doi.org/10.1056/NEJMp038099.
- Chen K, Collins G, Wang H, Toh JWT. Pathological features and prognostication in colorectal cancer. Curr Oncol. 2021;28(6):5356-83. https://doi.org/10.3390/curroncol28060447.

- Cohen SA, Laurino M, Bowen DJ, Upton MP, Pritchard C, Hisama F, et al. Initiation of universal tumor screening for Lynch syndrome in colorectal cancer patients as a model for the implementation of genetic information into clinical oncology practice. Cancer. 2016;122(3):393-401. https://doi.org/10.1002/cncr.29758.
- Dekker E, Tanis PJ, Vleugels JLA, Kasi PM, Wallace MB. Colorectal cancer. Lancet. 2019;394(10207):1467-80. https://doi.org/10.1016/ S0140-6736(19)32319-0.
- Fonseca LM, Quites LV, Cabral MMDA, Silva RG, Luz MMP, Lacerda Filho A. Câncer colorretal: resultados da avaliação patológica padronizada de 521 casos operados no Hospital das Clínicas da UFMG. Rev Bras Colo-Proctol. 2011;31(1):17-25. https://doi. org/10.1590/S0101-98802011000100003.
- Girardon DT, Jacobi LF, Moraes AB. Epidemiologia de pacientes com câncer colorretal submetidos a tratamento cirúrgico em hospital público de referência. Revista Saúde e Desenvolvimento Humano. 2022;10(1):1-15 http://dx.doi.org/10.18316/sdh.v10i1.7426.
- Grady WM, Carethers JM. Genomic and epigenetic instability in colorectalcancer pathogenesis. Gastroenterology. 2008;135(4):1079-99. https://doi.org/10.1053/j.gastro.2008.07.076.
- Hendriks YMC, de Jong AE, Morreau H, Tops CMJ, Vasen HF, Wijnen JT, et al. Diagnostic approach and management of Lynch syndrome (hereditary nonpolyposis colorectal carcinoma): a guide for clinicians. CA Cancer J Clin. 2006;56(4):213-25. https://doi. org/10.3322/canjclin.56.4.213.
- Kalantzis I, Nonni A, Pavlakis K, Delicha EM, Miltiadou K, Kosmas C, et al. Clinicopathological differences and correlations between right and left colon cancer. World J Clin Cases. 2020;8(8):1424-43. https://doi.org/10.12998/wjcc.v8.i8.1424.
- Kumar V, Abbas A, Aster J. Robbins & Cotran patologia bases patológicas das doenças. 9º ed. Rio de Janeiro: Grupo GEN; 2016.
- Lanza G, Gafà R, Santini A, Maestri I, Guerzoni L, Cavazzini L. Immunohistochemical test for MLH1 and MSH2 expression predicts clinical outcome in stage II and III colorectal cancer patients. J Clin Oncol. 2006;24(15):2359-67. https://doi.org/10.1200/ JCO.2005.03.2433.
- Loupakis F, Yang D, Yau L, Feng S, Cremolini C, Zhang W, et al. Primary tumor location as a prognostic factor in metastatic colorectal cancer. J Natl Cancer Inst. 2015;107(3):dju427. https://doi.org/10.1093/jnci/dju427.
- Marzouk O, Schofield J. Review of histopathological and molecular prognostic features in colorectal cancer. Cancers (Basel). 2011;3(2):2767-810. https://doi.org/10.3390/cancers3022767.
- Mattiuzzi C, Lippi G. Current cancer epidemiology. J Epidemiol Glob Health. 2019;9(4):217-22. https://doi.org/10.2991/jegh.k.191008.001.
- Nagtegaal ID, Odze RD, Klimstra D, Paradis V, Rugge M, Schirmacher P, et al. The 2019 WHO classification of tumours of the digestive system. Histopathology. 2020;76(2):182-8. https://doi.org/10.1111/ his.13975.
- Parada AA, Venco FE, Varca-Neto MR, El Ibrahim R, Poletti PB, Brito HP, et al. Which lesions are at higher risk of developing colorectal carcinomas: superficially elevated serrated lesions or depressed lesions? Arq Bras Cir Dig. 2023;35:e1716. https://doi. org/10.1590/0102-672020220002e1716.
- 21. Petrelli F, Ghidini M, Cabiddu M, Pezzica E, Corti D, Turati L, et al. Microsatellite instability and survival in stage II colorectal cancer: a systematic review and meta-analysis. Anticancer Res. 2019;39(12):6431-41.https://doi.org/10.21873/anticanres.13857.
- Raut CP, Pawlik TM, Rodriguez-Bigas MA. Clinicopathologic features in colorectal cancer patients with microsatellite instability. Mutat Res. 2004;568(2):275-82. https://doi.org/10.1016/j.mrfmmm.2004.05.025.
- 23. Santos AIC. Cancro colorretal emestadio avançado: a alta instabilidade de microssatélites no prognóstico [thesis]. Porto: Universidade do Porto; 2021. Available at: https://repositorio-aberto.up.pt/bitstream/10216/134477/2/479500.pdf. Accessed: 01/30/2023.
- 24. Santos MO. Estimativa/2020 incidência de cancer no Brasil. Rev Bras Cancerol. 2020;66(1):e-00927. https://doi.org/10.32635/2176-9745.RBC.2020v66n1.927.

- Sardinha AHL, Nunes PP, Almeida JS. Perfil epidemiológico de casos do câncer colorretal em hospital de referência no Maranhão, Brasil. Mundo da Saúde 2021;45:606-14. https://doi.org/10.15343/0104-7809.202145606614.
- Silva M, Errante PR. Câncer colorretal: fatores de risco, diagnóstico e tratamento. Revista UNILUS Ensino e Pesquisa. 2016;13(33):133-40.
- Simões JC, Hasegawa RK. Câncer do cólon e reto. In: Simões JC. Câncer – estadiamento & tratamento. 8ª ed. São Paulo: Lemar & Goi; 2018. p. 225-43.
- Tejpar S, Stintzing S, Ciardiello F, Tabernero J, Van Cutsem E, Beier F, et al. Prognostic and predictive relevance of primary tumor location in patients with RAS wild-type metastatic colorectal cancer: retrospective analyses of the CRYSTAL and FIRE-3 trials. JAMA Oncol. 2017;3(2):194-201. https://doi.org/10.1001/jamaoncol.2016.3797.
- Umar A, Boland CR, Terdiman JP, Syngal S, de la Chapelle A, Rüschoff J, et al. Revised Bethesda Guidelines for hereditary nonpolyposis colorectal cancer (Lynch syndrome) and microsatellite instability. J Natl Cancer Inst. 2004;96(4):261-8. https://doi.org/10.1093/jnci/ djh034.
- 30. Ward R, Meagher A, Tomlinson I, O'Connor T, Norrie M, Wu R, et al. Microsatellite instability and the clinicopathological features of sporadic colorectal cancer. Gut. 2001;48(6):821-9. https://doi.org/10.1136/gut.48.6.821.
- 31. Weiss JM, Pfau PR, O'Connor ES, King J, LoConte N, Kennedy G, et al. Mortality by stage for right- versus left-sided colon cancer: analysis of surveillance, epidemiology, and end results--Medicare data. J Clin Oncol. 2011;29(33):4401-9. https://doi.org/10.1200/JCO.2011.36.4414.